# Mutation of the parkinsonism gene ATP13A2 causes neuronal ceroid-lipofuscinosis

Jose Bras<sup>1</sup>, Alain Verloes<sup>2,3</sup>, Susanne A. Schneider<sup>4</sup>, Sara E. Mole<sup>5,6,7,\*,†</sup> and Rita J. Guerreiro<sup>1,\*,†</sup>

Received February 7, 2012; Revised and Accepted February 28, 2012

Neuronal ceroid lipofuscinoses (NCLs) comprise a heterogeneous group of metabolic storage diseases that present with the accumulation of autofluorescent lipopigment, neurodegeneration and premature death. Nine genes have been thus far identified as the cause of different types of NCL, with ages at onset ranging from around birth to adult, although the underlying etiology of the disease still remains elusive. We present a family with typical NCL pathology in which we performed exome sequencing and identified a single homozygous mutation in *ATP13A2* that fully segregates with disease within the family. Mutations in *ATP13A2* are a known cause of Kufor–Rakeb syndrome (KRS), a rare parkinsonian phenotype with juvenile onset. These data show that NCL and KRS may share etiological features and implicate the lysosomal pathway in Parkinson's disease.

## INTRODUCTION

The neuronal ceroid lipofuscinoses (NCLs) are a heterogeneous group of inherited progressive degenerative diseases that affect the brain and sometimes the retina. They are characterized by lysosomal accumulation of autofluorescent lipopigment that display typical ultrastructural patterns (1). There are now nine genes known to contain pathogenic mutations causing NCL: *CLN1* (*PPT1* [MIM 256730]), *CLN2* (*TPP1* [MIM 204500]), *CLN3* (MIM 204200), *CLN4* (*DNAJC5* (MIM 611203)), *CLN5* (MIM 256731), *CLN6* (MIM 601780), *CLN7* (*MFSD8* [MIM 610951]), *CLN8* (MIM 600143), *CLN10* (*CTSD* [MIM 610127]) that cause onset at varying ages from birth to adulthood. Despite these recent extraordinary advances in the identification of causative genes, the etiology of the disease remains elusive.

Recently, two reports (2,3) in the same dog model for a late-onset NCL suggested that mutations in ATP13A2 might be the cause of the disease in that animal. ATP13A2 belongs to the P-type superfamily of ATPases that transport inorganic cations and other substrates across cell membranes. It has previously been shown in humans that loss-of-function mutations in ATP13A2 cause Kufor-Rakeb syndrome (KRS), a very rare form of autosomal-recessive hereditary parkinsonism with dementia and juvenile onset (4). The relationship between the disease presented by the dog model of NCL and KRS is not evident, as the clinical features of both diseases do not appear to overlap significantly. KRS typically presents with rigidity, bradykinesia, spasticity, supranuclear upgaze paresis and dementia. NCL disease varies according to the underlying gene defect and severity of mutation, but typically includes seizures, a progressive intellectual and motor deterioration,

<sup>&</sup>lt;sup>1</sup>Department of Molecular Neuroscience, Institute of Neurology, UCL, Queen Square, London WC1N 3BG, UK,

<sup>&</sup>lt;sup>2</sup>Department of Genetics, Robert Debré University Hospital and INSERM U676, Paris Fr 75019, France,

<sup>&</sup>lt;sup>3</sup>Department of Genetics, Liège University Hospital, Belgium, <sup>4</sup>Department of Neurology, University Lubeck, Germany, <sup>5</sup>MRC Laboratory for Molecular Cell Biology, <sup>6</sup>Molecular Medicines Unit, Institute of Child Health and <sup>7</sup>Department of Genetics, Evolution and Environment, University College London, Gower Street, London WC1E 6BT, UK

<sup>\*</sup>To whom correspondence should be addressed. Tel: +44 2034483936; Fax: +44 2078331017; Email: r.guerreiro@ucl.ac.uk (R.G.); s.mole@ucl.ac.uk (S.M.)

<sup>†</sup>Equally contributing authors.

<sup>©</sup> The Author 2012. Published by Oxford University Press.

This is an Open Access article distributed under the terms of the Creative Commons Attribution Non-Commercial License (http://creativecommons.org/licenses/by-nc/2.5), which permits unrestricted non-commercial use, distribution, and reproduction in any medium, provided the original work is properly cited.

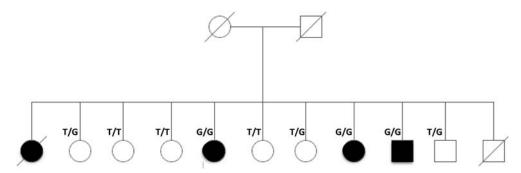

**Figure 1.** Pedigree of the family studied. Pedigree showing complete segregation of p.M810R mutation in *ATP13A2* in the available family members. T is the reference allele, while G represents the mutation.

and in children but usually not adult onset cases, visual failure. In addition, NCL shows autofluorescent storage material with typical ultrastructural patterns and in most juvenile onset cases vacuolated lymphocytes (5). Brain magnetic resonance imaging shows global atrophy for both syndromes, while iron deposition is typically seen only in KRS.

Here, we present a large NCL family from Belgium (Fig. 1), in which, although extensively studied in the past (6-8), no mutation underlying the disease had been identified. The clinical history of affected siblings is similar. All affected showed difficulties in learning from around the ages of 8 years, with vacuolated lymphocytes and ultrastructural pathology that resembled that for NCL. The index case (II-1) had an unsteady gait, myoclonus and mood disturbance from age 11 to 13, progressing to clear extrapyramidal involvement with akinesia and rigidity, and dysarthric speech over the next 5 years. At this point, the patient was found to be responsive to L-dopa, but although considered, a diagnosis of young-onset Parkinson's disease was not made. Interestingly, following L-dopa administration, the patients developed dyskinesias something that parallels what has been reported in KRS (9,10). At age 25, myoclonus was severe, speech was unintelligible, there was loss of muscle strength, amyotrophy and the patient was wheelchair bound. Neurological exam showed evidence of pyramidal involvement, cerebellar ataxia and bulbar syndrome (dysphonia, dysphagia and dysarthria). There was no apparent retinal involvement, although the patient was reported to have slow vertical ocular movements, which is also interesting given the known occurrence of supranuclear gaze palsy with upgaze restriction in KRS, and the patient eventually died at age 36 of pulmonary emboli. Muscle biopsy showed numerous subsarcolemmal autofluorescence bodies with a fingerprint appearance in electron microscopy and suggestion of neurogenic muscular atrophy. Post-mortem pathological examination showed abundant neuronal and glial lipofuscinosis involving the cortex, basal nuclei, cerebellum, but sparing the white matter, with whorled lamellar inclusions typical of NCL in electron microscopy. Lipofuscin deposits were confirmed in the retina.

The additional three affected individuals in this kindred showed a combination of progressive spinocerebellar ataxia, bulbar syndrome, extrapyramidal and pyramidal involvement, and intellectual deterioration (Table 1) [for additional clinical details and fludeoxyglucose-positron emission tomography findings see (7,8)].

Table 1. Summary of the clinical descriptions of the affected individuals

Patients	II-1	II-5	II-8	II-9
Gender	Female	Female	Male	Female
Age at onset	13	14	13	16
Age at examination	35	31	26	28
Rigidity	+++	+++	+	+
Akinesia	+++	++	+++	++
Rest tremor	++	_	_	N/A
Dysarthria/dysphasia	++	+	++	+
Uncoordinated movements	+	_	+	+
Behavioural instability	++	_	+	_
Intellectual impairment	++	+	+	+
Response to levodopa	+++	+++	++	+

Adapted from (8).

# **RESULTS**

In this work, we identified a unique homozygous mutation in ATP13A2 in a family with apparent autosomal-recessive juvenile onset NCL, using exome sequencing. We have, in addition, tested other available NCL families with onset in the juvenile or adult age range in which the genetic basis is unknown for mutations in ATP13A2 (n=14), but have not found further mutations. Nonetheless, the exome data, together with previous reports in the dog model and  $in\ silico$  analysis of the mutation, clearly show causality of this variant in autosomal–recessive NCL.

From the cleaned set of results, generated from the exome sequencing of three individuals, we excluded all the variants that were not present in both affected siblings, and all the variants shared by the unaffected individual. From this list, we excluded all the synonymous variants, which led us to a final number of 25 variants (Supplementary Material, Table S1). Of these, only one was shared in the homozygous state in the affected individuals, c.T2429G in exon 22 of *ATP13A2*. This predicts the missense change p.Met810Arg. We also considered the hypothesis of compound heterozygous mutations being the underlying cause of disease. However, we did not identify compound heterozygous mutations that segregated with the disease in these three individuals.

Having all the living members of this kindred available at time of collection meant that we were able to verify segregation of the mutation in the family. We performed Sanger sequencing for exon 22 (RefSeq ID: NM\_001141974) in all

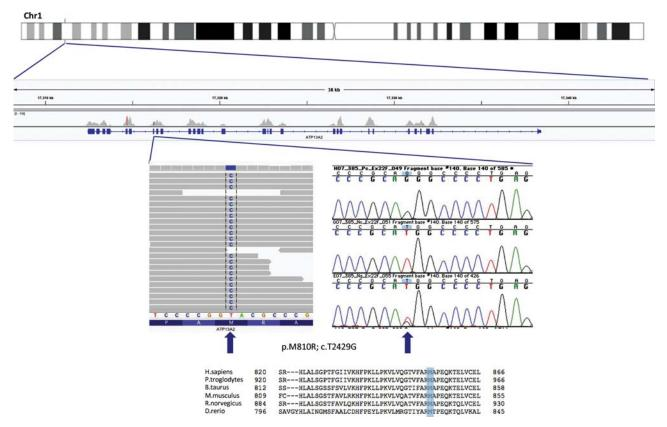

**Figure 2.** Identification of a homozygous mutation in *ATP13A2*. Figure showing the region on chromosome 1 where *ATP13A2* is located, with the coverage and variant calling obtained from exome sequencing at the p.M810R locus for one affected sibling. Also shown are Sanger sequencing traces for one affected and two unaffected samples from the family and the protein sequence comparison displaying high conservation between species. The top panel on the chromatogram shows the affected individual (homozygous G at the position), while the two bottom panels show unaffected individuals (one homozygous wild-type and one heterozygous).

available samples and results showed complete segregation in the family (Fig. 1).

No mutations have been reported in residue 810 in other individuals with KRS or the dog model of NCL thus far; additionally, this is a highly conserved residue in ATP13A2 (Fig. 2), mutation of this residue is absent from the most recent single nucleotide polymorphism database (dbSNP) (Build 135, which includes the latest 1000 Genomes data as well as other large-scale population exome sequencing studies, comprising a number in excess of 3000 individuals with European ancestry and 1000 individuals with African ancestry) and both SIFT and PolyPhen2 attribute this variant with a very high probability of being deleterious (SIFT score is 0 while PolyPhen score is 1.000).

# **DISCUSSION**

The vast majority of mutations in *ATP13A2* associated with KRS are truncating mutations arising by deletion, duplication, insertion or splice site mutations (11), although there are two reports of missense variants causing KRS (9,12). It is not yet clear if there is a relationship between mutation type and disease severity. The mechanism through which mutations in *ATP13A2* cause KRS is not fully understood, although it has been previously shown that the wild-type protein is located

in the perimeter lysosomal membrane of transiently transfected cells, while the unstable truncated mutants are retained in the endoplasmic reticulum and degraded by the proteasome (4). We have previously proposed a lysosomal pathway for parkinsonism syndromes, centred around ceramide metabolism, where we have hypothesized that ATP13A2 mutations could be involved (13). Briefly, following the discovery that mutations in GBA, a gene known to cause the lysosomal storage disease Gaucher's disease, are also a risk factor for Parkinson's disease (PD), we hypothesized that ceramide metabolism could play an important role in the pathogenesis of PD. The link we proposed between ATP13A2 mutations and ceramide metabolism, although not a direct one, was based on the fact that ATP13A2 is a lysosomal transport protein thought to be responsible for the maintenance of lysosomal pH, where ceramide is metabolized. The hypothesis was based on increased intracellular levels of ceramide, derived from reduced activity of several proteins in the lysosomal pathway. Among them were GBA, ATP13A2, PANK2 and PLA2G6.

The implications of the present results are 2-fold: first they indicate that KRS and NCL, although separate clinical entities, share etiology components; secondly, we provide further support that a lysosomal pathway underlies the pathobiology of another parkinsonism syndrome, in addition to the

previously confirmed GBA (14), PANK2 (15) and PLA2G6 (16)-linked diseases. Following the identification of risk conferring variability at GBA, which was conclusively demonstrated to be the strongest risk factor known for PD. identifying mutations in ATP13A2 in confirmed NCL cases undoubtedly corroborate the presence of parallels between these two types of disorders. It is also interesting to note that parkinsonism has previously been reported in NCL disease families (17-21). Parkinson-like movement disorder is always part of juvenile CLN3 disease (1). In fact, the frequency of parkinsonian signs in NCL disease and the partial phenotypic overlap between Kufor-Rakeb and NCL led Farias and colleagues to predict that Kufor-Rakeb is an NCL (3). Currently, there is no definitive pathological evidence of this as no Kufor-Rakeb brain tissue is available for the neuropathology study. However, biopsy analysis of a sural nerve from one KRS patient revealed cytoplasmic inclusions in Schwann cells and smooth muscle cells (22), which may be interpreted as reminiscent of NCL inclusions. Furthermore, the brains of NCL patients caused by Cathepsin D deficiency (CLN10 disease) show intense α-synuclein staining (23). Given the parallels between NCL and Parkinsonian disorders, it was surprising that the Tibetan terriers with NCL disease caused by ATP13A2 mutation did not present with signs of parkinsonism (3). From these data, it is tempting to propose that at least some cases of NCL disease and KRS are two different clinical entities belonging to the same ethiological disease spectrum, where ATP13A2 specifically and lysosomal pathways, in general, play pivotal roles in the neurodegenerative processes.

We propose that, in accordance with a new NCL classification scheme (1), the gene *ATP13A2* should be linked to the symbol *CLN12*.

In summary, we present conclusive evidence that mutations in the parkinsonism gene *ATP13A2* underlie a form of juvenile NCL, suggesting not only that these two diseases share pathobiological features, but also that KRS is indeed linked to the lysosomal pathway, a feature that is becoming increasingly evident for a variety of parkinsonian phenotypes.

# **MATERIALS AND METHODS**

Exome sequencing was performed on three individuals from this family: two affected (II-5, II-9) and an unaffected sibling (II-4). The approach used assumed a recessive mode of inheritance where shared variants could be determined in the affected cases and subsequently filtered out in the unaffected, while maintaining the number of sequencing runs to a minimum. Genomic DNA was prepared according to Illumina's TruSeq Sample Preparation v3 (Illumina, CA, USA) and capture was performed with Illumina's TruSeq Exome Enrichment according to the manufacturer's instructions. Sequencing was performed in Illumina's HiSeq2000 using 100 bp paired-end reads.

Following quality-control procedures, samples yielded between 7.1 and 8.5 Gb of high quality, aligned data. This amount of data represented mean target coverage between  $55.9-65.6\times$ , percentages of targets covered at greater than or equal to  $10\times$  of 88.9-90.6% and less than 1% of targets

not being covered at least once. Sequence alignment and variant calling were performed against the reference human genome (UCSC hg19) using bwa (24) and the Genome Analysis Toolkit (25). PCR duplicates were removed prior to variant calling using the Picard software (http://picard.sourceforge.net/index.shtml). Based on the hypothesis that the mutation underlying this rare familial disease was not present in the general population, we excluded all SNPs identified in the 1000 Genomes project (www.1000genomes.org/) or in dbSNP (http://www.ncbi.nlm.nih.gov/projects/SNP/, Build 132). We thank the Rare NCL Gene Consortium for encouraging collaborative research on variant NCL cases, and the families and physicians for providing samples.

### SUPPLEMENTARY MATERIAL

Supplementary Material is available at *HMG* online.

Conflict of Interest statement. None declared.

### **FUNDING**

This work was supported in part by the Wellcome Trust/MRC Joint Call in Neurodegeneration award (WT089698), the European Union Seventh Framework Programme (FP7/2007-2013) under grant agreement no. 281234, the Medical Research Council (core support at LMCB) and the Batten Disease Support and Research Association, USA. Funding to pay the Open Access publication charges for this article was provided by the Wellcome Trust.

### REFERENCES

- Mole, S.E., Williams, R.E. and Goebel, H.H. (2011) The Neuronal Ceroid Lipofuscinoses (Batten Disease). Oxford University Press, Oxford.
- 2. Wohlke, A., Philipp, U., Bock, P., Beineke, A., Lichtner, P., Meitinger, T. and Distl, O. (2011) A one base pair deletion in the canine ATP13A2 gene causes exon skipping and late-onset neuronal ceroid lipofuscinosis in the Tibetan terrier. *PLoS Genet.*, 7, e1002304.
- Farias, F.H., Zeng, R., Johnson, G.S., Wininger, F.A., Taylor, J.F., Schnabel, R.D., McKay, S.D., Sanders, D.N., Lohi, H., Seppala, E.H. et al. (2011) A truncating mutation in ATP13A2 is responsible for adult-onset neuronal ceroid lipofuscinosis in Tibetan terriers. Neurobiol. Dis., 42, 468–474.
- Ramirez, A., Heimbach, A., Grundemann, J., Stiller, B., Hampshire, D., Cid, L.P., Goebel, I., Mubaidin, A.F., Wriekat, A.L., Roeper, J. et al. (2006) Hereditary parkinsonism with dementia is caused by mutations in ATP13A2, encoding a lysosomal type 5 P-type ATPase. *Nat. Genet.*, 38, 1184–1191.
- Anderson, G., Smith, V.V., Malone, M. and Sebire, N.J. (2005) Blood film examination for vacuolated lymphocytes in the diagnosis of metabolic disorders; retrospective experience of more than 2,500 cases from a single centre. J. Clin. Pathol., 58, 1305–1310.
- Carlier, G. and Dubru, J.M. (1979) Familial juvenile Parkinsonism. *Acta Paediatr. Belg.*, 32, 123–127.
- Tome, F.M., Brunet, P., Fardeau, M., Hentati, F. and Reix, J. (1985)
   Familial disorder of the central and peripheral nervous systems with particular cytoplasmic lamellated inclusions in peripheral nerves, muscle satellite cells, and blood capillaries. *Acta Neuropathol.*, 68, 209–217.
- De Volder, A.G., Cirelli, S., de Barsy, T., Brucher, J.M., Bol, A., Michel, C. and Goffinet, A.M. (1990) Neuronal ceroid-lipofuscinosis: preferential metabolic alterations in thalamus and posterior association cortex demonstrated by PET. J. Neurol. Neurosurg. Psychiatry, 53, 1063– 1067.

- Di Fonzo, A., Chien, H.F., Socal, M., Giraudo, S., Tassorelli, C., Iliceto, G., Fabbrini, G., Marconi, R., Fincati, E., Abbruzzese, G. et al. (2007) ATP13A2 missense mutations in juvenile parkinsonism and young onset Parkinson disease. Neurology, 68, 1557–1562.
- Crosiers, D., Ceulemans, B., Meeus, B., Nuytemans, K., Pals, P., Van Broeckhoven, C., Cras, P. and Theuns, J. (2011) Juvenile dystonia-parkinsonism and dementia caused by a novel ATP13A2 frameshift mutation. *Parkinsonism Relat. Disord.*, 17, 135–138.
- Vilarino-Guell, C., Soto, A.I., Lincoln, S.J., Ben Yahmed, S., Kefi, M., Heckman, M.G., Hulihan, M.M., Chai, H., Diehl, N.N., Amouri, R. et al. (2009) ATP13A2 variability in Parkinson disease. Hum. Mutat., 30, 406–410.
- Ning, Y.P., Kanai, K., Tomiyama, H., Li, Y., Funayama, M., Yoshino, H., Sato, S., Asahina, M., Kuwabara, S., Takeda, A. et al. (2008) PARK9-linked parkinsonism in eastern Asia: mutation detection in ATP13A2 and clinical phenotype. Neurology, 70, 1491–1493.
- Bras, J., Singleton, A., Cookson, M.R. and Hardy, J. (2008) Emerging pathways in genetic Parkinson's disease: potential role of ceramide metabolism in Lewy body disease. FEBS J., 275, 5767–5773.
- Sidransky, E., Nalls, M.A., Aasly, J.O., Aharon-Peretz, J., Annesi, G., Barbosa, E.R., Bar-Shira, A., Berg, D., Bras, J., Brice, A. et al. (2009) Multicenter analysis of glucocerebrosidase mutations in Parkinson's disease. N. Engl. J. Med., 361, 1651–1661.
- Hannun, Y.A. and Obeid, L.M. (2008) Principles of bioactive lipid signalling: lessons from sphingolipids. *Nat. Rev. Mol. Cell Biol.*, 9, 139–150.
- 16. Lei, X., Zhang, S., Bohrer, A., Bao, S., Song, H. and Ramanadham, S. (2007) The group VIA calcium-independent phospholipase A2 participates in ER stress-induced INS-1 insulinoma cell apoptosis by promoting ceramide generation via hydrolysis of sphingomyelins by neutral sphingomyelinase. *Biochemistry*, 46, 10170–10185.
- 17. Burneo, J.G., Arnold, T., Palmer, C.A., Kuzniecky, R.I., Oh, S.J. and Faught, E. (2003) Adult-onset neuronal ceroid lipofuscinosis (Kufs

- disease) with autosomal dominant inheritance in Alabama. *Epilepsia*, **44**, 841–846.
- Berkovic, S.F., Carpenter, S., Andermann, F., Andermann, E. and Wolfe,
   L.S. (1988) Kufs' disease: a critical reappraisal. *Brain*, 111, 27–62.
- Nijssen, P.C., Brusse, E., Leyten, A.C., Martin, J.J., Teepen, J.L. and Roos, R.A. (2002) Autosomal dominant adult neuronal ceroid lipofuscinosis: parkinsonism due to both striatal and nigral dysfunction. *Mov. Disord.*, 17, 482–487.
- Taschner, P.E., de Vos, N., Thompson, A.D., Callen, D.F., Doggett, N., Mole, S.E., Dooley, T.P., Barth, P.G. and Breuning, M.H. (1995) Chromosome 16 microdeletion in a patient with juvenile neuronal ceroid lipofuscinosis (Batten disease). *Am. J. Hum. Genet.*, **56**, 663–668.
- Lavrov, A.Y., Ilyna, E.S., Zakharova, E.Y., Boukina, A.M. and Tishkanina, S.V. (2002) The first three Russian cases of classical, late-infantile, neuronal ceroid lipofuscinosis. *Eur. J. Paediatr. Neurol.*, 6, 161–164
- Paisan-Ruiz, C., Guevara, R., Federoff, M., Hanagasi, H., Sina, F., Elahi, E., Schneider, S.A., Schwingenschuh, P., Bajaj, N., Emre, M. et al. (2010) Early-onset L-dopa-responsive parkinsonism with pyramidal signs due to ATP13A2, PLA2G6, FBXO7 and spatacsin mutations. Mov. Disord., 25, 1791–1800.
- Cullen, V., Lindfors, M., Ng, J., Paetau, A., Swinton, E., Kolodziej, P., Boston, H., Saftig, P., Woulfe, J., Feany, M.B. et al. (2009) Cathepsin D expression level affects alpha-synuclein processing, aggregation, and toxicity in vivo. Mol. Brain, 2, 5.
- Li, H. and Durbin, R. (2009) Fast and accurate short read alignment with Burrows-Wheeler transform. *Bioinformatics*, 25, 1754–1760.
- McKenna, A., Hanna, M., Banks, E., Sivachenko, A., Cibulskis, K., Kernytsky, A., Garimella, K., Altshuler, D., Gabriel, S., Daly, M. et al. (2010) The genome analysis toolkit: a MapReduce framework for analyzing next-generation DNA sequencing data. Genome Res., 20, 1297–1303.