Cancer Science



Myasthenic crisis and polymyositis induced by one dose of nivolumab

Toshihiro Kimura,¹ Satoshi Fukushima,¹ Azusa Miyashita,¹ Jun Aoi,¹ Masatoshi Jinnin,¹ Takayuki Kosaka,² Yukio Ando,² Masakazu Matsukawa,³ Hiroyuki Inoue,⁴ Kazuma Kiyotani,⁴ Jae-Hyun Park,⁴ Yusuke Nakamura⁴ and Hironobu Ihn¹

Departments of ¹Dermatology and Plastic Surgery; ²Neurology, Faculty of Life Sciences, Kumamoto University, Kumamoto; ³Cardiovascular Center, National Hospital Organization Kumamoto Medical Center, Kumamoto, Japan; ⁴Section of Hematology/Oncology, Department of Medicine, The University of Chicago, Chicago, Illinois, USA

Key words

Melanoma, myasthenia gravis, myositis, nivolumab, tumor-infiltrating lymphocyte

Correspondence

Satoshi Fukushima, Department of Dermatology and Plastic Surgery, Faculty of Life Sciences, Kumamoto University, 1-1-1 Honjo, Chuo-ku, Kumamoto 860-8556, Japan. Tel: +81-96-373-5233; Fax: +81-96-373-5235; E-mail: satoshi.fukushima.tb@gmail.com

Funding Information

This work was supported by JSPS KAKENHI Grant Number 15K09772.

Received March 22, 2016; Revised April 21, 2016; Accepted April 23, 2016

Cancer Sci 107 (2016) 1055–1058

doi: 10.1111/cas.12961

An 80-year-old man, who developed multiple lymph node and skin metastasis of malignant melanoma, received nivolumab monotherapy. Two weeks after the first dose, he experienced anorexia and fatigue, and suffered from progressive, severe dyspnea and muscle weakness. We diagnosed him with myocarditis, myositis, and myasthenic crisis induced by nivolumab. We commenced steroid therapy, immune absorption therapy, plasma exchange therapy, and i.v. immunoglobulin therapy, and succeeded in saving his life. Because his serum level of anti-acetylcholine receptor antibodies in a sample collected before nivolumab treatment were positive and were elevated significantly after nivolumab, we suspected that nivolumab triggered a severe autoimmune response, which progressed subclinical myasthenia gravis to myasthenic crisis. We carried out T cell receptor repertoire analysis using next-generation sequencing technologies and identified infiltration of clonally expanded T cell populations in the skeletal muscle after nivolumab treatment, implying a very strong T cell immune response against muscular cells. To avoid severe immune-related adverse events, the exclusion of patients with subclinical autoimmune disease is very important for treatment with immune checkpoint inhibitors.

mmune checkpoint inhibitors (ICI) have shown efficacy for treatment of metastatic melanoma, $^{(1,2)}$ lung cancer, and renal cell carcinoma. Immune checkpoint inhibitors are expected to be applicable to a wide range of cancers. However, ICI have a relatively high incidence of severe and sometimes life-threatening immune-related adverse events (irAEs). At present, no good biomarker is available to predict such irAEs. It is imperative to identify the biomarkers that can predict the risk of severe irAEs. Here we report a melanoma patient who developed severe myocarditis, myositis, and myasthenia gravis (MG) after only one dose of nivolumab. By comprehensive analysis of T cell receptor (TCR) repertoires of T lymphocytes in skeletal muscle tissue, melanoma tumor tissue, and PBMC samples, we identified oligoclonal expansion of T cells in the muscle tissues, implying a strong T cell response in the tissue, as well as drastic systemic immunological changes that were evoked by the nivolumab treatment.

Materials and Methods

Patient. An 80-year-old man developed multiple lymph node and skin metastasis 10 months after surgical resection of primary cutaneous melanoma on the left heel. No *BRAF*

© 2016 The Authors. Cancer Science published by John Wiley & Sons Australia, Ltd on behalf of Japanese Cancer Association. This is an open access article under the terms of the Creative Commons

This is an open access article under the terms of the Creative Commons Attribution-NonCommercial-NoDerivs License, which permits use and distribution in any medium, provided the original work is properly cited, the use is noncommercial and no modifications or adaptations are made. mutations were found. After one cycle of dacarbazine therapy, he received nivolumab at a dose of 2 mg/kg. Two weeks after nivolumab treatment, the patient experienced anorexia and fatigue and, 3 days later, he suffered from progressive, severe dyspnea and muscle weakness. Soon after transportation to the hospital, he was apneic and was quickly intubated. Echocardiography revealed dyssynchrony of the left ventricle and apex. The laboratory data showed elevated levels of creatine kinase (CK) of 7740 IU/L (Fig. 1a) and CK-MB of 121 IU/L. As no clinically significant stenosis of the coronary artery was observed, we suspected autoimmune myocarditis induced by nivolumab. After conservative treatment, dyssynchrony of the heart recovered, but weakness of the respiratory muscles, orbicularis oculi muscles, and proximal skeletal muscles appeared. We undertook a muscle biopsy and diagnosed him with myositis, complicated with myasthenic crisis because the serum level of anti-acetylcholine receptor antibodies (AChR-Ab) were elevated to 28 nmol/L (normal limit <0.2 nmol/L). Serum levels of anti-aminoacyl tRNA synthetase antibodies and anti-muscle-specific kinase antibodies were negative. He had no history of autoimmune disorders before the nivolumab treatment, therefore all of the clinical conditions were

Report Myasthenic crisis and polymyositis

www.wileyonlinelibrary.com/journal/cas

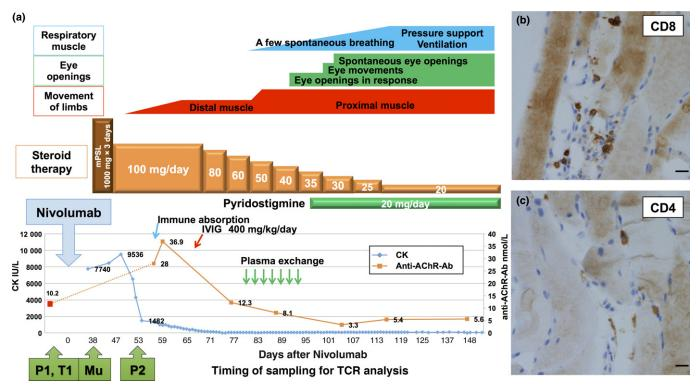

Fig. 1. (a) Clinical course of an 80-year-old man with myocarditis, myositis, and myasthenic crisis induced by nivolumab. Creatine kinase (CK) and anti-acetylcholine receptor antibodies (AChR-Ab) were increased after nivolumab treatment. The steroid pulse, immune absorption, iv. Ig therapy (IVIG), and plasma exchange therapy decreased CK and anti-AChR-Ab levels. (b, c) Immunohistochemistry of CD8 (b) and CD4 (c) in skeletal muscle biopsy. Scale bar = 20 µm. Mu, skeletal muscle tissue; P1, PBMC sample before nivolumab treatment; P2, PBMC sample after nivolumab treatment; T1, melanoma tumor tissue before nivolumab treatment.

considered to be induced by nivolumab. We commenced 3 days of steroid pulse therapy (1000 mg/day) followed by oral prednisolone at a dose of 1 mg/kg, which was tapered to 20 mg/day after the serum CK level decreased to the normal level. For myasthenic crisis, we carried out immune absorption therapy, plasma exchange therapy, and i.v. Ig therapy (400 mg/kg/day). After these treatments, symptoms in his respiratory muscles, peripheral limbs, and eye opening improved, and the serum level of anti-AChR-Ab decreased to 3.3 nmol/L. After 4 months of treatment in our intensive care unit, the patient is currently receiving maintenance therapy of 20 mg/day prednisolone and low-dose pyridostigmine and continuing rehabilitation in the general ward. The condition of his skin metastasis and left inguinal lymph node metastasis is currently stable, and no new metastatic lesion has appeared. We investigated the serum level of anti-AChR-Ab in a sample collected before nivolumab treatment and confirmed that it were 10.2 nmol/L. The anti-AChR-Ab were thought to exist subclinically and increased following nivolumab treatment, resulting in myasthenic crisis.

T cell receptor repertoire analysis. Total RNA from inflamed skeletal muscle tissue after nivolumab treatment, melanoma tumor tissue (T1) before nivolumab treatment, and PBMC samples before (P1) and after (P2) nivolumab treatment as controls were isolated, and then a TCR repertoire analysis was carried out using a next-generation sequencer MiSeq (Illumina, San Diego, CA, USA).⁽³⁾

Gene expression assays. Gene expression analysis for several immune-related genes, including *CD3*, *CD4*, and *CD8* (T cell markers), *TBX21* and *GATA3* (master regulators of Th1 and Th2 cells), *FOXP3* (regulatory T cell [Treg] marker), and

GZMA and *PRF1* (cytolytic activity) in PBMC P1 and P2 samples using TaqMan gene expression assays (Life Technologies, Foster City, CA, USA) were carried out.

Results

T cell receptor repertoire analysis. High numbers of infiltrated T cells were found in the skeletal muscle biopsy. Immunohistochemical staining revealed that CD4⁺ and CD8⁺ T lymphocytes infiltrated into the muscle fibers (Fig. 1b,c). To characterize these T cells, we used a TCR repertoire analysis. As shown in Figure 2, the read frequencies of five TCR- α and two TCR- β clonotypes were as high as >5% (5.7–16.2%) in the inflamed skeletal muscle tissue. Although most of these clonotypes were also detected in the PBMC samples (P1 and P2) as well as in a melanoma tissue (T1), the read frequencies in those samples were very low (<0.08%; Fig. 3). In addition, we identified strong enrichment (>1.0% frequency) of four TCR- β clonotypes (as the read depth of TCR- α was not high enough, we focused on TCR- β) which were different from the clonotypes observed in the muscle tissue, in PBMC (P2) after nivolumab treatment. The frequencies of these four TCR- β clonotypes in the P1 sample were 0.00027-0.0013%, indicating more than 1000-fold expansion triggered by inhibition of the interaction between programmed cell death protein-1 (PD-1) and its ligand (PD-L1), although it is not clear whether their enrichment was associated with any pathological processes.

Gene expression assays. To further characterize the systemic immune signature before and after nivolumab treatment, we also carried out gene expression analysis for several immunerelated genes. Gene expression levels of CD8 and cytolytic activity markers, as well as ratios of CD8/FOXP3, CD8/CD4, TBX21/GATA3, GZMA/CD3, and PRF1/CD3, were significantly increased at 1.3- to 120-fold after severe MG compared with those before nivolumab treatment. Interestingly, expression levels of CD4 and FOXP3 were robustly decreased to 1.6% and 9.4%, respectively (Fig. 4). These results indicate that, although the patient was considered to be in the immunotolerant phase while receiving 100 mg oral prednisolone after steroid pulse therapy, nivolumab treatment shifted the Th1/Th2 balance towards Th1 polarization and decreased the Treg subpopulation, leading to the systemic activation of autoreactive CD8⁺ cytotoxic T lymphocyte (CTL) effectors with a higher cytolytic activity that could extravasate and infiltrate into the peripheral tissues, such as muscle, to cause a severe adverse reaction. As the CD4⁺ T cell population was extremely low in the peripheral blood in the autoimmune condition, we assume that pre-existing autoreactive B cells producing anti-AChR-Ab

may also be activated by the PD-1/PD-L1 inhibition and resulted in a high titer of anti-AChR-Ab during his treatment period.

Discussion

Blood before

nivolumab (P1)

It is notable that only a single dose of nivolumab induced such a large change in the T cell population. We speculate that several CTL clonotypes, increased by nivolumab treatment, are involved in myositis, myocarditis, and MG. A case of MG who had anti-AChR-Ab subclinically before nivolumab therapy has been reported.⁽⁴⁾ Our patient was complicated with myocarditis and myositis, not only MG. Another case of myositis induced by atorvastatin and nivolumab has been reported, but our patient has not taken any statins.⁽⁵⁾ Infiltrations of T cells into muscle tissue in rhabdomyolysis is unusual, therefore we thought that autoimmune myositis was induced by nivolumab in our patient. Suzuki *et al.*⁽⁶⁾ reported that 0.8% of MG patients have complicated myositis and/or

Melanoma (T1)

Muscle (Mu)

10.8%

16.2%

12.4%

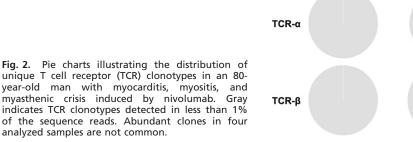

Top 30 TCR-α clonotype of Mu

Blood after

nivolumab (P2)

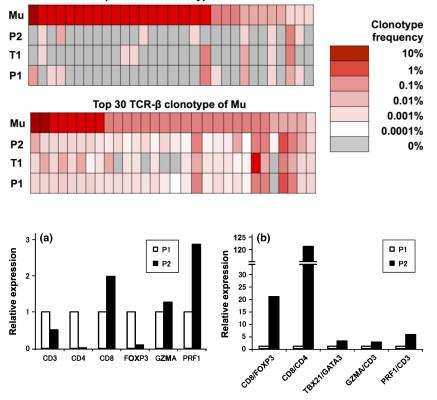

Fig. 3. Heatmaps represent frequencies of 30 dominantly detected T cell receptor (TCR) clonotypes in skeletal muscle tissue (Mu) after nivolumab treatment in an 80-year-old man with myocarditis, myositis, and myasthenic crisis. The *x*-axis indicates each unique CDR3 sequence. Scale bar = frequency from 0% to 10%.

Fig. 4. Immune-related gene expression analysis in blood samples before (P1) and after (P2) nivolumab treatment in an 80-year-old man with myocarditis, myositis, and myasthenic crisis. The y-axis indicates expression level of each gene relative to that of P1 (a) or the expression ratio relative to that of P1 (b). Expression levels of each gene were normalized to GAPDH.

myocarditis. Although the detailed mechanism of the complication of myositis/myocarditis and MG is not clear, a similar phenomenon might have been evoked in our patient.

The reason why nivolumab treatment drastically decreased CD4 and FoxP3 expression levels in peripheral blood remains unclear, but one possibility is that the predominant expansion of autoreactive CTLs could have competitively suppressed the generation or recruitment of CD4⁺ T or Treg cells in circulating blood.

To avoid the severe irAEs, the exclusion of patients with subclinical autoimmune disease could be a very important consideration for the treatment of ICI. Monitoring of anti-AChR-Ab before nivolumab treatment could be a prediction tool to

References

- 1 Hodi FS, O'Day SJ, McDermott DF, *et al.* Improved survival with ipilimumab in patients with metastatic melanoma. *N Engl J Med* 2010; **363**: 711–23.
- 2 Larkin J, Hodi FS, Wolchok JD. Combined nivolumab and ipilimumab or monotherapy in untreated melanoma. N Engl J Med 2015; 373: 1270–1.
- 3 Fang H, Yamaguchi R, Liu X, *et al.* Quantitative T cell repertoire analysis by deep cDNA sequencing of T cell receptor α and β chains using next-generation sequencing (NGS). *Oncoimmunology* 2014; **3**: e968467.

avoid MG. More importantly, development of predictive immune biomarkers to avoid the various kinds of irAEs is urgently needed.

Acknowledgments

We thank Maho Ide for data collection.

Disclosure Statement

The authers have no conflict of interest.

- 4 Shirai T, Sano T, Kamijo F, *et al.* Acetylcholine receptor binding antibodyassociated myasthenia gravis and rhabdomyolysis induced by nivolumab in a patient with melanoma. *Jpn J Clin Oncol* 2016; **46**: 86–8.
- 5 Yoshioka M, Kambe N, Yamamoto Y, Suehiro K, Matsue H. Case of respiratory discomfort due to myositis after administration of nivolumab. *J Dermatol* 2015; 42: 1008–9.
- 6 Suzuki S, Utsugisawa K, Yoshikawa H, *et al.* Autoimmune targets of heart and skeletal muscles in myasthenia gravis. *Arch Neurol* 2009; **66**: 1334–8.