Dobutamine-induced takotsubo cardiomyopathy: A systematic review of the literature and case report

Shokoufeh Hajsadeghi, Mohammad Hossein Rahbar, Aida Iranpour, Ali Salehi¹, Omolbanin Asadi², Scott R. Jafarian³ Research Center for Prevention of Cardiovascular Disease, Institute of Endocrinology and Metabolism, Iran University of Medical Sciences; Tehran-*Iran*

¹Departments of Internal Medicine, Hazrat-e Rasool General Hospital, Iran University of Medical Sciences; Tehran-*Iran* ²Endocrine Research Center, Institute of Endocrinology and Metabolism, Iran University of Medical Science; Tehran-*Iran* ³Departments of Medicine, Clinical Pharmacology, Vanderbilt University Medical Center; Nashville, *TN-USA*

Introduction

Takotsubo cardiomyopathy (TCM) or transient left ventricular (LV) apical ballooning syndrome was first noted in 1991 in five Japanese men and is characterized by a clinical syndrome mimicking acute myocardial infarction (1). Although the exact pathogenesis of TCM has not been described yet, catecholamine surge and alteration of responses to different types of receptors on the endocardium leading to microvascular dys-

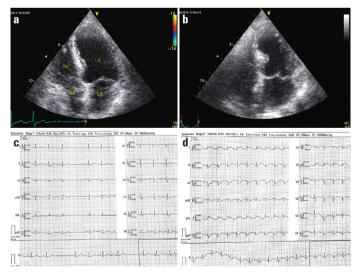

Figure 1. Baseline TTE showed no wall motion abnormality in a 4-chamber view with LVEF of 55% (panel A), and a concomitant ECG showed a sinus rhythm with SA arrest and no ST-T change (panel C). TTE at peak of the test in 4-chamber view showed akinetic myocardium from the mid to apical part of septum with LVEF of 25% (panel B), and a concomitant ECG showed an ST elevation in I, aVL, V2 with subtle ST depression in inferior leads at peak of test (panel D). ECG -electrocardiogram; LA - left atrium; LV - left ventricle; LVEF - left ventricle ejection fraction; RA - right atrium; RV - right ventricle; SA - sinoatrial node; TTE - transthoracic echocardiogram

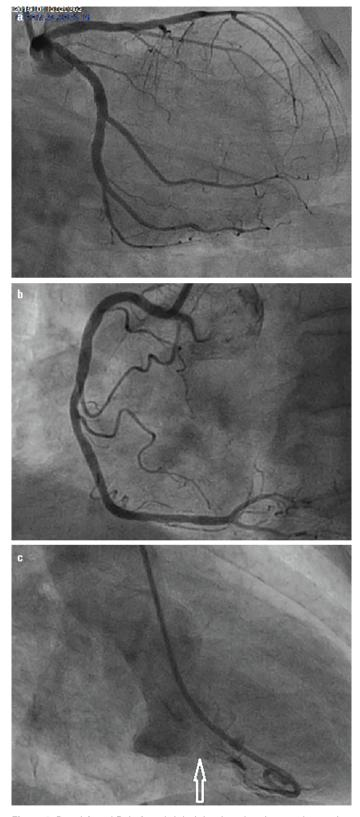

Figure 2. Panel A and B. Left and right injection showing no obstructing lesion in left and right coronary arteries. Panel C. Left ventriculogram showing hyper dynamic basal myocardial segments associated with anterior akinesia (white arrow)

function is currently the most widely accepted theory (2). A recent systematic review demonstrated that despite emotional or physical stress, catecholamine surge resulted from pharmacologic stress could also precipitate TCM and that the most common medication associated with drug-induced TCM was epinephrine followed by dobutamine, a strong β 1 agonist (3). Dobutamine stress echocardiography (DSE) is a noninvasive test used to assess any stress-induced regional wall motion abnormalities. Vasospasm and/or a catecholamine surge may be triggered by dobutamine due to its inotropic effect (4).

Although DSE is generally considered a safe procedure, it has been shown that TCM can occur either during the peak stress or recovery period of the test (5). Here, we report a case of DSE-induced TCM along with a systematical review of 21 studies (22 patients) with similar scenarios and present clinical difference between DSE-induced and classic TCM.

Case Report

A 74-year-old female was referred for evaluation of pain in the left arm. She reported no chest pain or dyspnea on exertion, but her past medical history was noteworthy due to hypertension, diabetes, and dyslipidemia. Her baseline electrocardiogram (ECG) showed sinoatrial node arrest without a significant ST-T change (Fig. 1, panel C). Her resting echocardiogram was normal, but to evaluate a possible regional wall motion abnormality (RWMA), DSE was performed. A standard dobutamine/ atropine protocol was used with 10 mcg/kg/min dose increments at 3 min intervals. At stage 5, the dobutamine dose was increased to 40 mcg/kg/min and the patient experienced severe diaphoresis but no chest pain. ECG revealed a significant ST segment elevation in the anterolateral leads, along with premature ventricular couplet contractions (Fig. 1, panel D); in a concomitant echocardiographic image, we noticed an akinetic myocardium from the mid to apical part of the septum and a reduced left ventricular ejection fraction (LVEF) of 25% at the peak of the test (Fig. 1, panel B).

The patient underwent an immediate coronary angiography; it showed normal epicardial coronary arteries, but a left ventriculogram revealed features suggestive of TCM (Fig. 2). Peak serum troponin I concentration was elevated to 7 μ g/L. Our patient received diuretics, β -blockers, nitrates, and angiotensin converting enzyme (ACE) inhibitors and a follow-up echocardiography in 4 weeks, which showed a good systolic function with no resting RWMA.

Literature and Discussion

This systematic review was performed according to the Preferred Reporting Items and checklist for Systematic Reviews

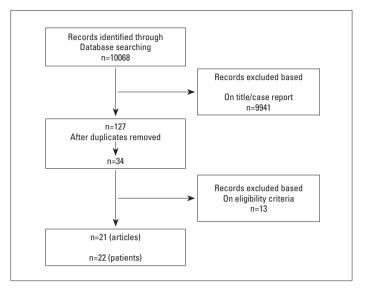

Figure 3. Flow diagram describing searching strategy and study selection

and Meta-Analyses (PRISMA) (6). We searched the Cochrane Library, MEDLINE (via PUBMED), and EMBASE (up to May 20, 2017) to identify relevant reports. The search terms were selected according to the Medical Subject Heading terms: "Broken Heart Syndrome", "Takotsubo Syndrome", "Transient Apical Ballooning Syndrome", "Apical Ballooning Syndrome", "Takotsubo cardiomyopathy", "Inverted Takotsubo", "Reverse Takotsubo" and "Dobutamine stress echocardiography." These themes were combined with "Dobutamine" using "AND". Also, we included "Case report" publications in any language and in title and abstract.

Preliminary searches resulted in 34 records. All records imported from Cochrane Library, MEDLINE, and EMBASE are shown in a table (Supplementary File 1). This table was used for study selection based on eligibility criteria.

Eligibility criteria

- Development of TCM only after pharmacologic stress with dobutamine during stress echocardiography or myocardial perfusion scan or MRI
- Absence of other comorbidities that could precipitate or induce cardiomyopathy including Duchenne muscular dystrophy, heart transplant, subarachnoid hemorrhage, and consumption of chemotherapy agents
- 3. Articles in English language

Two expert cardiologists identified 21 relevant publications (22 patients; Fig. 3). Data extraction of 22 patients was performed and demographic variables, clinical presentation, type of TCM, ECG findings, cardiac enzymes, and outcome of all patients were studied. Categorical variables are expressed as percentage and continuous variables as mean±SD. A written consent was obtained from our patient for publishing her medical records.

We identified 22 patients from 21 articles of TCM associated with dobutamine stress imaging either echocardiography or

Table 1. Analysis of 22 patients with dobutamine stress test-induced takotsubo cardiomyopathy Study Are Say Study Are Say									
	Study	Age	Sex	Туре	Symptom	ECG	Dose of Dobutamine	cTnl level	Follow-up
1	Arias AM et al. ⁸	77	Female	Apical type EF: 34%	СР	ST- elevation	40 mcg/ kg/min	Not available	Complete resolution
2	Mosley II et al. ⁴	50	Female	Apical type EF: 20%	СР	ST- elevation	30 mcg/ kg/Min	2.56	Near Complete resolution
3	Silberbauer J et al. ¹⁹	75	Female	Apical type	СР	ST- elevation	30 mcg/ kg/min	1.06	Complete resolution
4	Mosley II et al. ⁴	74	Female	Apical type EF: 35%	СР	ST elevation	40 mcg/ kg/min	2.40	Complete resolution
5	Margey R et al. ²⁰	61	Female	Apical type	Dyspnea	ST elevation, ventricular bigeminy	40 mcg/ kg/min	4.8	Complete resolution
6	Shah BN et al.⁵	85	Female	Apical type	Dyspnea	ST elevation	Recovery period	2.62	Complete resolution
7	Cherian J et al. ¹⁶	85	Female	Apical type EF: 35%	Asymptomatic	ST elevation	, Recovery period	Not available	Patient expired
8	Chia PL et al. ¹³	53	Male	Inverted type EF: 20%	СР	No ST-T change	40 mcg/ kg/min	Not increased	Complete resolution
9	Chandraprakasam et al. ¹⁴	48	Female	Midventricular type	СР	LAHB, ntricular bigeminy	40 mcg/	0.41	Complete resolution
10	Kumar A et al. ²¹	66	Female	Apical type	СР	ST elevation	40 mcg/ kg/min	0.73	Complete
11	Cadeddu C et al. ¹²	48	Female	Inverted type EF: 28%	Asymptomatic	No ST-T change	40 mcg/ kg/min	Not increased	Complete resolution
12	Yu AF et al. ²²	52	Male	Apical type	Abdominal pain	ST elevation	40 mcg/ kg/min	Not available	Complete
13	Vasconcelos FFJ et al. ²³	76	Female	Apical type	Asymptomatic	ST elevation	40 mcg/ kg/min	0.8	Complete
14	D'Aloia A et al. ²⁴	56	Female	Apical type EF: 35%	СР	ST depression	30 mcg/ kg/min	5.65	Complete resolution
15	Skolnick AH et al. ²⁵	53	Female	Apical type	СР	ST elevation	40 mcg/ kg/min	7	Complete resolution
16	Meimoun P et al. ²⁶	63	Female	Apical type + SAM	Asymptomatic	No ST change	30 mcg/ kg/min	-	Complete resolution
17	Chaparro-Muñoz M et al. ²⁷	62	Female	Apical type	СР	T wave abnormalities	20 mcg/ kg/min	1.83	Complete resolution
18	Uznanska B et al. ²⁸	59	Female	Apical type EF: 45%	СР	T wave abnormalities	10 mcg/ kg/min	0.28	Complete
19	Brewington SD et al. ¹⁷	72	Female	Apical type	СР	ST elevation, PVC	recovery	-	Complete
20	Bruder O et al. ²⁹	65	Female	Apical type	СР	ST elevation	40 mcg/ kg/min	9	Complete
21	Sonmez 0 et al. ³⁰	74	Female	Apical type EF: 45%	Asymptomatic	ST elevation	kg/min 5 mcg/ kg/min	0.5	Complete resolution
22	Fineschi M et al. ³¹	73	Male	Apical type	Asymptomatic	ST elevation	40 mcg/ kg/min	0.6	Complete resolution

CP - chest pain; cTnI - cardiac troponin I (normal value <0.01 ng/dL=mcg/L); DSE - dobutamine stress echocardiography; EF - ejection fraction; LAHB - left anterior hemiblock; WMA - wall motion abnormalities; SAM - systolic anterior motion of the mitral valve, TCM - takotsubo cardiomyopathy

myocardial perfusion scan (Table 1). The mean age of presentation was 64.86±11.64 years, with strong female predominance (n=19; 86%). The most common presenting symptoms were chest pain (n=13; 56%), dyspnea (n=2), and abdominal pain (n=1); six patients were asymptomatic. The dose of dobutamine given when symptoms began was 30-40 mcg/kg/min (n=16), 20 mcg/kg/min (n=1), 10 mcg/kg/min (n=1), 5 mcg/kg/min (n=1) and symptoms began during the recovery period in three patients. The most common type of TCM was the apical type (n=19); other types including inverted type (n=2) and midventricular type (n=1) were also seen. Patients younger than 55 years were more likely to have inverted type or midventricular type of cardiomyopathy. The mean cardiac troponin I level was 2.68±2.70 ng/dL, with normal value <0.01 ng/dL; however, the levels were not increased in two patients and were not available in five. ECG during peak stress revealed an ST elevation in most patients (n=15), no ST-T change (n=3), T wave abnormalities (n=2), ST depression (n=1), and left anterior fascicular block (n=1). A ventricular bigeminy was detected in two patients. Among three patients who did not evolve any ST-T change on ECG, two of them were asymptomatic. A complete resolution of any wall motion abnormality was achieved (n=20), except for a near complete resolution in one patient and death of one patient; patient developed pulseless electrical activity and could not be resuscitated. The patient's family declined an autopsy. The diagnosis of LV apical ballooning syndrome with LVOT obstruction secondary to dobutamine stress testing was presumed (16).

TCM is rare and sometimes an incidental finding affecting nearly 2%-3% of people, mostly in postmenopausal women who are diagnosed with myocardial infarction. According to the Mayo Clinic criteria, we need all of the following four criteria for a diagnosis of TCM: 1) transient hypokinesis, akinesis, or dyskinesis of the LV mid-segments; 2) the absence of obstructive coronary disease or angiographic evidence of acute plaque rupture; 3) new ECG abnormalities or an elevation in cardiac troponin levels; and 4) the absence of pheochromocytoma or myocarditis (7).

DSE is a noninvasive test that evaluates the "inotropic reserve" of dysfunctional but viable myocardium at rest by the administration of an inotropic agent. The standard protocol for DSE is graded dobutamine infusion in five 3-min stages starting at 5 mcg/kg/min followed by 10, 20, 30, and 40 mcg/kg/min. Atropine in a divided dose of 0.5 mg to a total of 2 mg is also administered as needed to increase the heart rate. During transthoracic echocardiography, an improvement in global or regional contractile function (inotropic reserve) suggests viable myocardium (9). Dobutamine stress testing is generally safe and well tolerated. Although both cardiac (e.g., arrhythmia, chest pain, left ventricular outflow tract obstruction) and noncardiac side effects can occur, serious complications such as ventricular fibrillation and myocardial infarction are rare, occurring in one of every 2000 studies (10). One of the rare complications of DSE is TCM since the main proposed and widely accepted mechanism

of TCM is an excess of catecholamine secretion; a condition that happens during DSE.

Our review showed that pharmacologic beta-adrenergic drug-induced TCM occurs in population similar to classic TCM, mostly in women aged 65 years or more. The most common presenting symptom in pharmacologic beta- adrenergic drug-induced TCM was chest pain and the most common ECG change was ST segment elevation; findings that were consistent with the International Takotsubo Registry study. However, in our review, six patients developed TCM without any symptoms; a finding that was inconsistent with classic TCM (11, 18). The troponin level was elevated in 11 (50%) patients with DSE-induced TCM, consistent with previous studies that showed troponin levels were elevated in nearly 87% of patients with TCM, with mean levels similar to those in patients with an acute coronary syndrome (12).

Our review along with previous studies showed that the most common type of wall motion abnormality is apical type, followed by inverted type in patients younger than 55 years (12, 13) or midventricular type of cardiomyopathy (14). A recent systematic review demonstrated that patients aged 45 years or less were less likely to have apical variant cardiomyopathy compared with patients aged 45 years or more (15). Although in most patients TCM occurred when the dose of dobutamine reached 30-40 mcg/kg/min, in three patients, it happened in the recovery period (5, 16, 17). Considering the outcomes, except for one patient, the wall motion abnormality was transient.

Conclusion

Pharmacologic stress including dobutamine infusion during stress echocardiography could precipitate TCM. In contrast to classic TCM, it can present even without any symptoms and can also occur in the recovery phase of the test. Mortality was seen in only one patient, but TCM could be a complicating factor while performing pharmacological stress tests and clinicians need to be vigilant throughout the test and the recovery period (1, 6).

Acknowledgements: The authors wish to thank Rozhin Pahlevani for guidance in literature review and data interpreting.

Funding: Scott R Jafarian-Kerman was supported by Grant NIH T32 GM007569.

References

 Gianni M, Dentali F, Grandi AM, Sumner G, Hiralal R, Lonn E. Apical ballooning syndrome or takotsubo cardiomyopathy: a systematic review. Eur Heart J 2006; 27: 1523-9.

- Nef HM, Möllmann H, Kostin S, Troidl C, Voss S, Weber M, et al. Tako-tsubo cardiomyopathy: intraindividual structural analysis in the acute phase and after functional recovery. Eur Heart J 2007; 28: 2456–64.
- 3. Kido K, Guglin M. Drug-Induced Takotsubo Cardiomyopathy. J Cardiovasc Pharmacol Ther 2017; 22: 552-63.
- Mosley WJ 2nd, Manuchehry A, McEvoy C, Rigolin V. Takotsubo cardiomyopathy induced by dobutamine infusion: a new phenomenon or an old disease with a new name. Echocardiography 2010; 27: E30-3.
- Shah BN, Simpson IA, Rakhit DJ. Takotsubo (apical ballooning) syndrome in the recovery period following dobutamine stress echocardiography: a first report. Eur J Echocardiogr 2011; 12: E5.
- 6. Liberati A, Altman DG, Tetzlaff J, Mulrow C, Gøtzsche PC, Ioannidis JP, et al. The PRISMA statement for reporting systematic reviews and meta-analyses of studies that evaluate health care interventions: explanation and elaboration. PLoS Med 2009; 6: e1000100.
- Bybee KA, Kara T, Prasad A, Lerman A, Barsness GW, Wright RS, et al. Systematic review: transient left ventricular apical ballooning: a syndrome that mimics ST-segment elevation myocardial infarction. Ann Intern Med 2004; 141: 858-65.
- Arias AM, Oberti PF, Pizarro R, Falconi ML, de Arenaza DP, Zeffiro S, et al. Dobutamine-Precipitated Takotsubo Cardiomyopathy Mimicking Acute Myocardial Infarction A Multimodality Image Approach. Circulation 2011; 124: e312-5.
- Pellikka PA, Nagueh SF, Elhendy AA, Kuehl CA, Sawada SG; American Society of Echocardiography. American Society of Echocardiography recommendations for performance, interpretation, and application of stress echocardiography. J Am Soc Echocardiogr 2007; 20: 1021-41.
- Mathias W Jr, Arruda A, Santos FC, Arruda AL, Mattos E, Osório A, et al. Safety of dobutamine-atropine stress echocardiography: a prospective experience of 4033 consecutive studies. J Am Soc Echocardiogr 1999; 12: 785-91.
- Templin C, Ghadri JR, Diekmann J, Napp LC, Bataiosu DR, Jaguszewski M, et al. Clinical Features and Outcomes of Takotsubo (Stress) Cardiomyopathy. N Engl J Med 2015; 373: 929-38.
- Cadeddu C, Nocco S, Cadeddu F, Deidda M, Bassareo P, Serra A, et al. Inverted Takotsubo cardiomyopathy induced by dobutamine stress echocardiography with atypical presentation. Case Rep Cardiol 2011; 2011: 413645.
- Chia PL, Lee E. Reverse Takotsubo pattern stress cardiomyopathy in a male patient induced during dobutamine stress echocardiography. Ann Acad Med Singapore 2012; 41: 264.
- Chandraprakasam S, Kanuri S, Hunter C. Mid-ventricular variant of dobutamine-induced stress cardiomyopathy. Res Cardiovasc Med 2015; 4: e25223.
- Nazir S, Lohani S, Tachamo N, Ghimire S, Poudel DR, Donato A. Takotsubo cardiomyopathy associated with epinephrine use: A systematic review and meta-analysis. Int J Cardiol 2017; 229: 67-70.
- Cherian J, Kothari S, Angelis D, Atef A, Downey B, Kirkpatrick J Jr. Atypical Takotsubo Cardiomyopathy: Dobutamine-Precipitated Apical Ballooning with Left Ventricular Outflow Tract Obstruction. Tex Heart Inst J 2008; 35: 73-5.
- 17. Brewington SD, Abbas AA, Dixon SR, Grines CL, O'Neill WW. Reproducible microvascular dysfunction with dobutamine infusion in Takotsubo cardiomyopathy presenting with ST segment elevation. Catheter Cardiovasc Interv 2006; 68: 769-74.
- 18. Eitel I, von Knobelsdorff-Brenkenhoff F, Bernhardt P, Carbone I,

Muellerleile K, Aldrovandi A, et al. Clinical characteristics and cardiovascular magnetic resonance findings in stress (takotsubo) cardiomyopathy. JAMA 2011; 306: 277-86.

- Silberbauer J, Hong P, Lloyd GW. Takotsubo cardiomyopathy (left ventricular ballooning syndrome) induced during dobutamine stress echocardiography. Eur J Echocardiogr 2008; 9: 136-8.
- Margey R, Diamond P, McCann H, Sugrue D. Dobutamine stress echo-induced apical ballooning (Takotsubo) syndrome. Eur J Echocardiogr 2009; 10: 395-9.
- Kumar A, Jenkins LA, Perez-Verdia A, Roongsritong C. Transient left ventricular apical ballooning during dobutamine myocardial perfusion imaging. Int J Cardiol 2008; 124: 378-80.
- 22. Yu AF, Mitter SS, Chaudhry HW. Apical ballooning syndrome precipitated by dobutamine stress testing. Heart Asia 2013; 5: 47-8.
- Vasconcelos Filho FJ, Gomes CA, Queiroz OA, Barreto JE. Dobutamine stress echocardiography-induced broken heart syndrome (Takotsubo Syndrome). Arq Bras Cardiol 2009; 93: e5-7.
- D'Aloia A, Caretta G, Vizzardi E, Zanini G, Bugatti S, Bonadei I, et al. Heart failure syndrome due to dobutamine stress echocardiography: Tako-Tsubo induced-cardiomiopathy. Panminerva Med 2012; 54: 53-5.
- 25. Skolnick AH, Michelin K, Nayar A, Fisher D, Kronzon I. Transient apical ballooning syndrome precipitated by dobutamine stress testing. Ann Intern Med 2009; 150: 501-2.
- Meimoun P, Clerc J, Botoro T, Elmkies F, Martis S, Zemir H, et al. Systolic anterior motion of the mitral valve in tako-tsubo cardiomyopathy: still a matter of debate?. Ann Cardiol Angeiol (Paris) 2015; 64: 385-9.
- Chaparro-Muñoz M, Recio-Mayoral A, Kaski JC, Brecker S, Sutherland GR. Myocardial stunning identified by using strain/ strain rate imaging during dobutamine stress echocardiography in a rare late recurrence of Tako–Tsubo syndrome. Int J Cardiol 2010; 145: e9-12.
- Uznańska B, Plewka M, Wierzbowska-Drabik K, Chrzanowski Ł, Kasprzak JD. Early prediction of ventricular recovery in Takotsubo syndrome using stress and contrast echocardiography. Med Sci Monit 2009; 15: CS89-94.
- Bruder O, Hunold P, Jochims M, Waltering KU, Sabin GV, Barkhausen J. Reversible late gadolinium enhancement in a case of Takotsubo cardiomyopathy following high-dose dobutamine stress MRI. Int J Cardiol 2008; 127: e22-4.
- Sonmez O, Duman C, Duzenli MA, Tokac M. Special attention for elderly women: atypical left ventricular apical ballooning syndrome induced by dobutamine stress test: a case report. J Am Geriatr Soc 2009; 57: 1735-6.
- Fineschi M, D'Ascenzi F, Sirbu V, Mondillo S, Pierli C. The role of optical coherence tomography in clarifying the mechanisms for dobutamine stress echocardiography-induced takotsubo cardiomyopathy. Echocardiography 2013; 30: E121-4.

Address for Correspondence: Aida Iranpour, MD,

Research Center for Prevention of Cardiovascular Disease, Institute of Endocrinology and Metabolism, Iran University of Medical Sciences; Tehran-*Iran* Phone: +982188945246 Fax: +982188945173 E-mail: iranpouraida@gmail.com ©Copyright 2018 by Turkish Society of Cardiology - Available online at www.anatoljcardiol.com DOI:10.14744/AnatolJCardiol.2018.78642

